## There are More Ways to Skin a Crusty Cat: Decoding Feline Dermatology











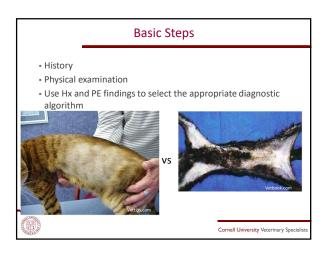

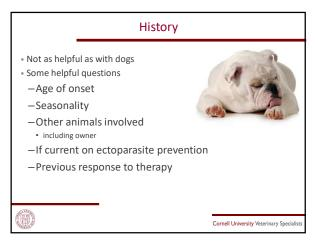





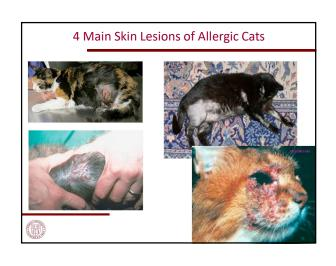



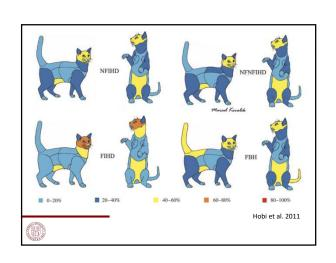

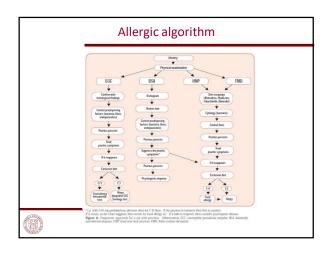

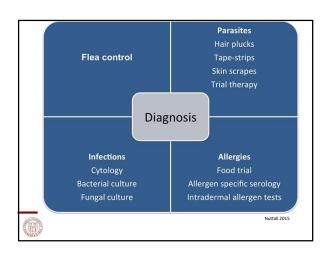

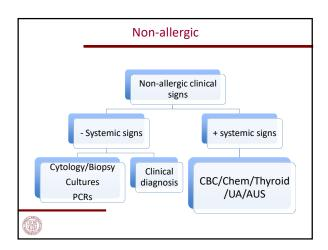

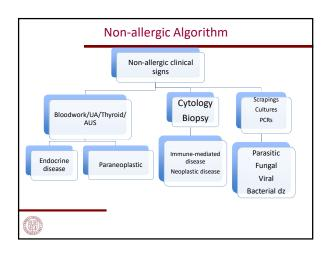

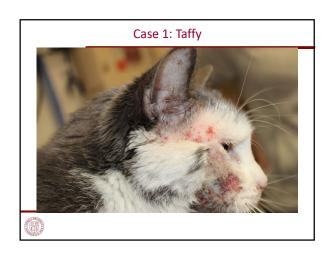

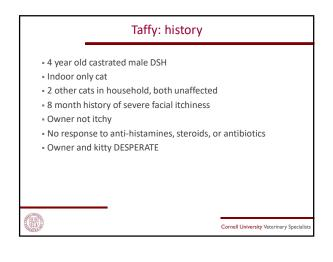

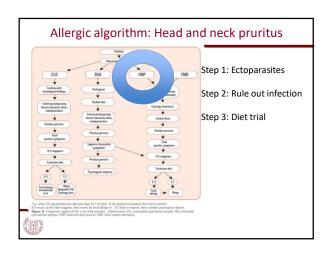

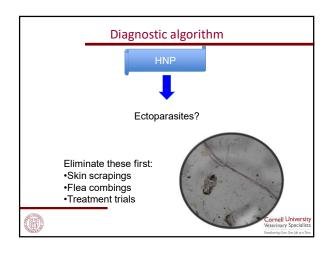

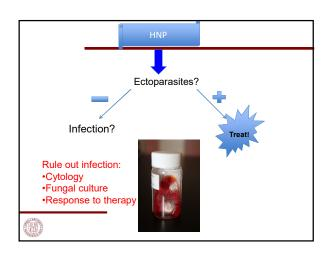

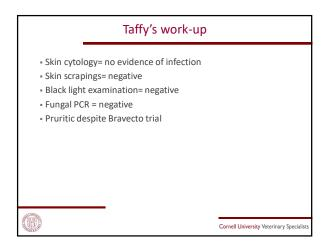

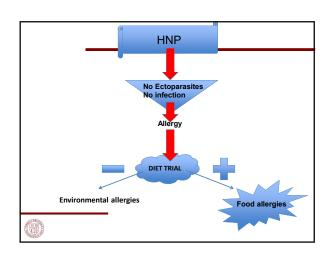



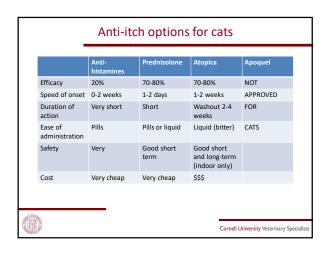

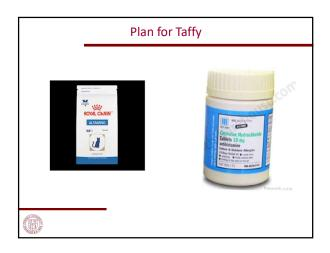



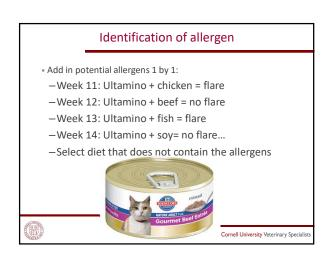

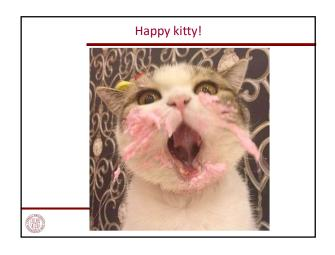



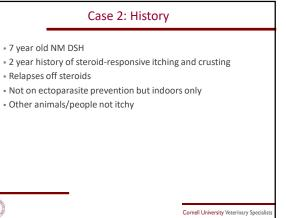

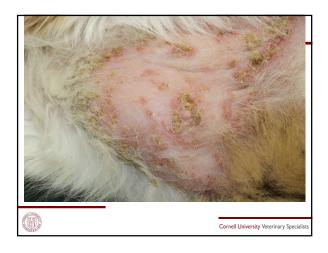

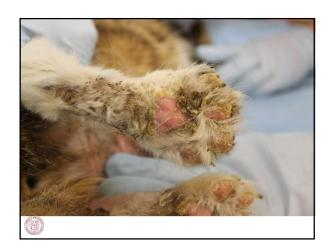

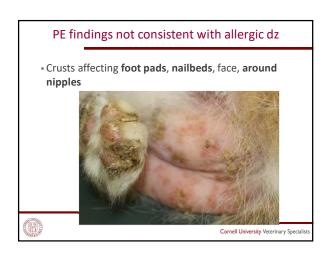

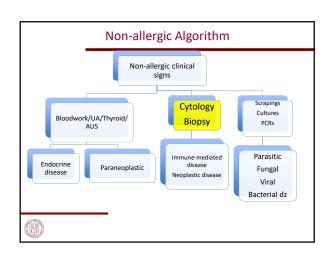

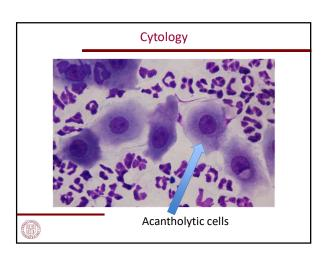

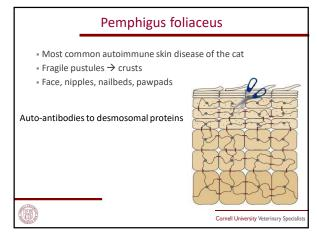

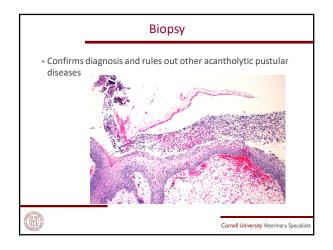

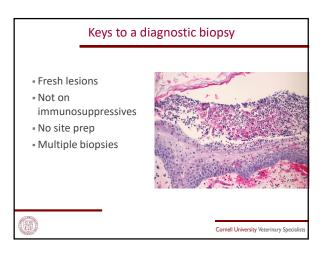





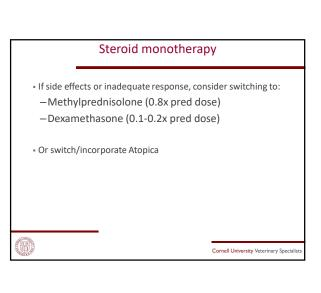

## Alternative treatment protocols

- Cyclosporine 7 mg/kg q 24 hr
- -Expensive
- -Liquid but tastes bad
- -Lag time to take effect
- −GI side effects, check FIV/FeLV
- Chlorambucil 0.1-0.2 mg/kg q 24-48 hr



## Follow-up

- Induction:
- -Prednisolone 2 mg/kg
- -Atopica 7 mg/kg
- 9 months post dx:
- -Atopica q48 hr





Cornell University Veterinary Specialis

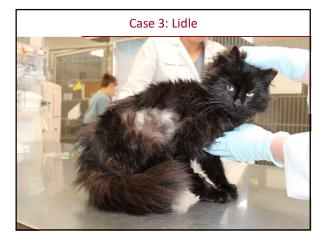

## Lidle: History

- 12 year old DLH
- Progressive weight loss
- Presented to IMED for further work-up
- Consultation with Dermatology for hair-loss while in hospital
- -Indoor-only cat
- -Only other pet is a rabbit (normal)
- -No flea/tick



Cornell University Veterinary Specialists

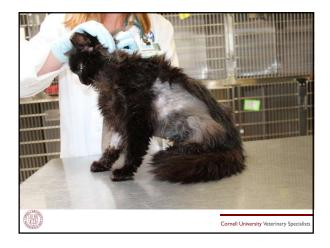



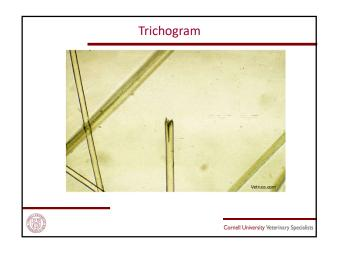



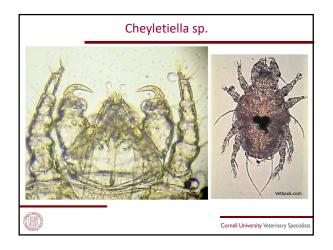





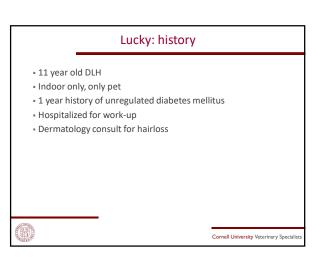



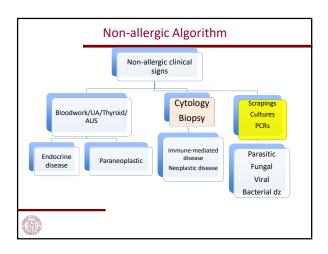

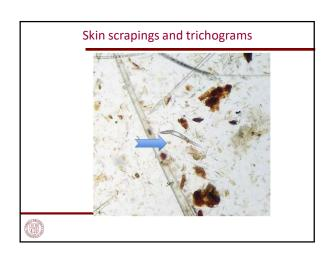

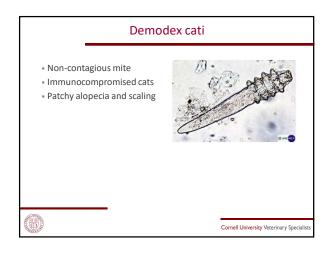

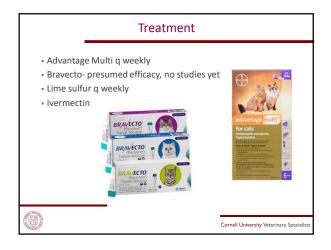



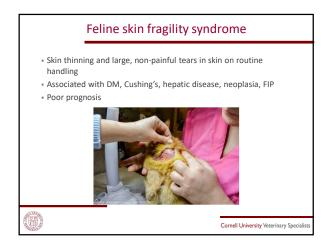

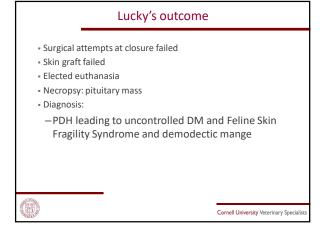







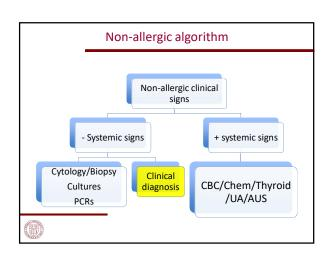

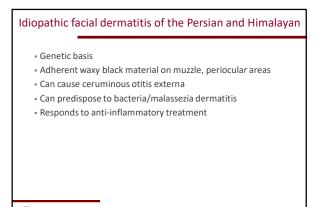

Cornell University Veterinary Specialist



